

COVID-19: case 59

P. Nespoli, P. Moretto, D. Sardo, P. Hosseinollahi, A. De Pascale, G. Garofalo, A. Veltri

AOU San Luigi Gonzaga, Orbassano, Radiodiagnostica, Direttore:
Prof. A. Veltri

30-year-old male
patient with general malaise and fever for 5 days. Cough and
dyspnea for two
days. No prior medical history.

Chest Radiography,
March 16, 2020:



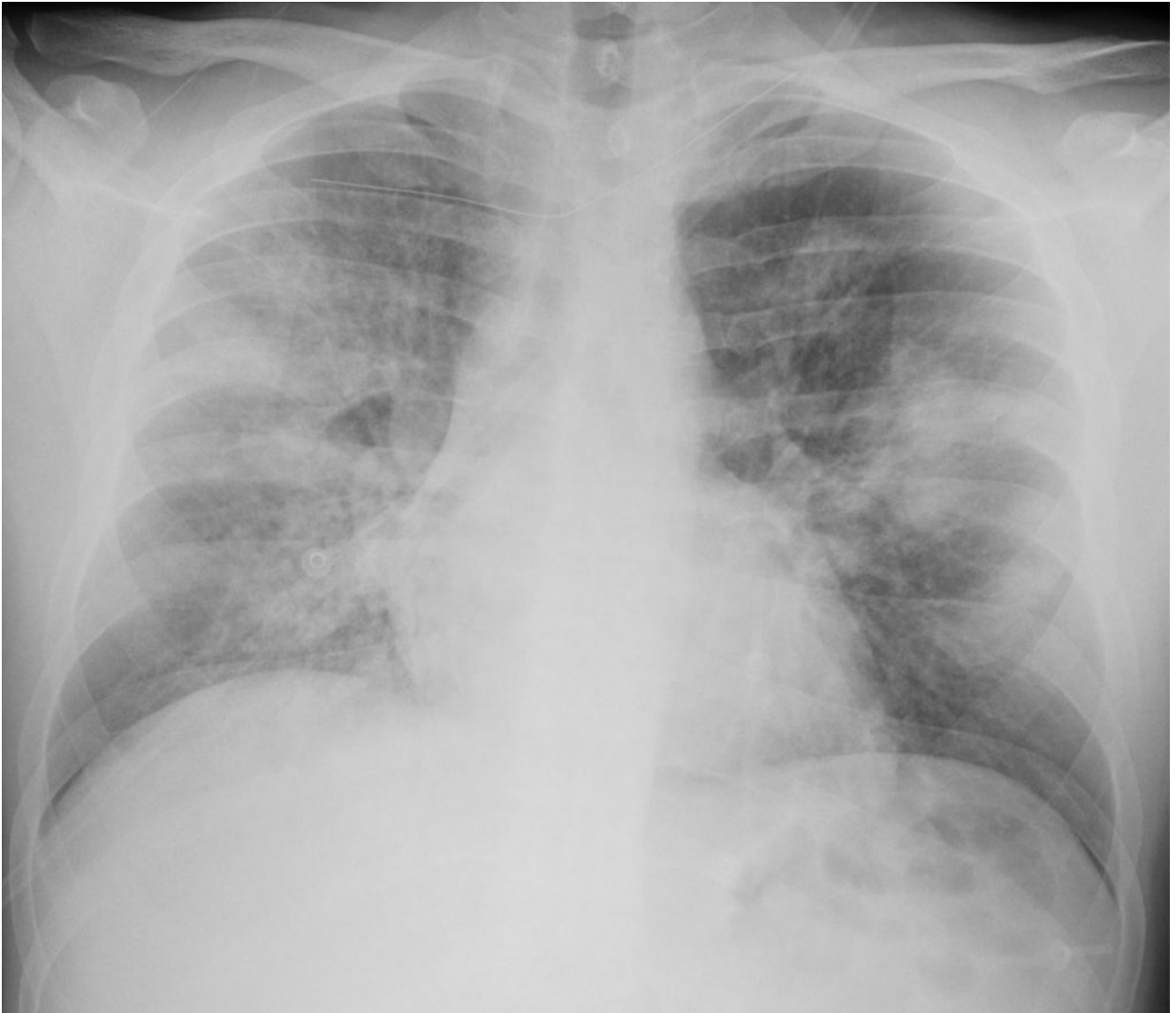

Bilateral pulmonary consolidations, predominantly in the right lung.