

COVID-19: case 66

Izzo Andrea, D'Aversa Lucia, Cerimoniale Giuseppe, Mazzella Giuseppe, Pergoli Pericle, Faiola Eugenio Leone, Casale Lorenzo, Di Pastena Francesca

U.O.C. Diagnostica per immagini – Ospedale “Dono Svizzero”
Formia DEA I livello– Asl Latina

71-year-old female

patient admitted to the ED with dyspnea and fever (39°C) for 3 days. Epidemiologic risk for SARS-CoV-2 exposure. Medical history: COPD.

Dyspnea,
tachypnea, pO₂ 93%.

RT-PCR on nasopharyngeal swab positive for SARS-CoV-2.

Chest radiography:



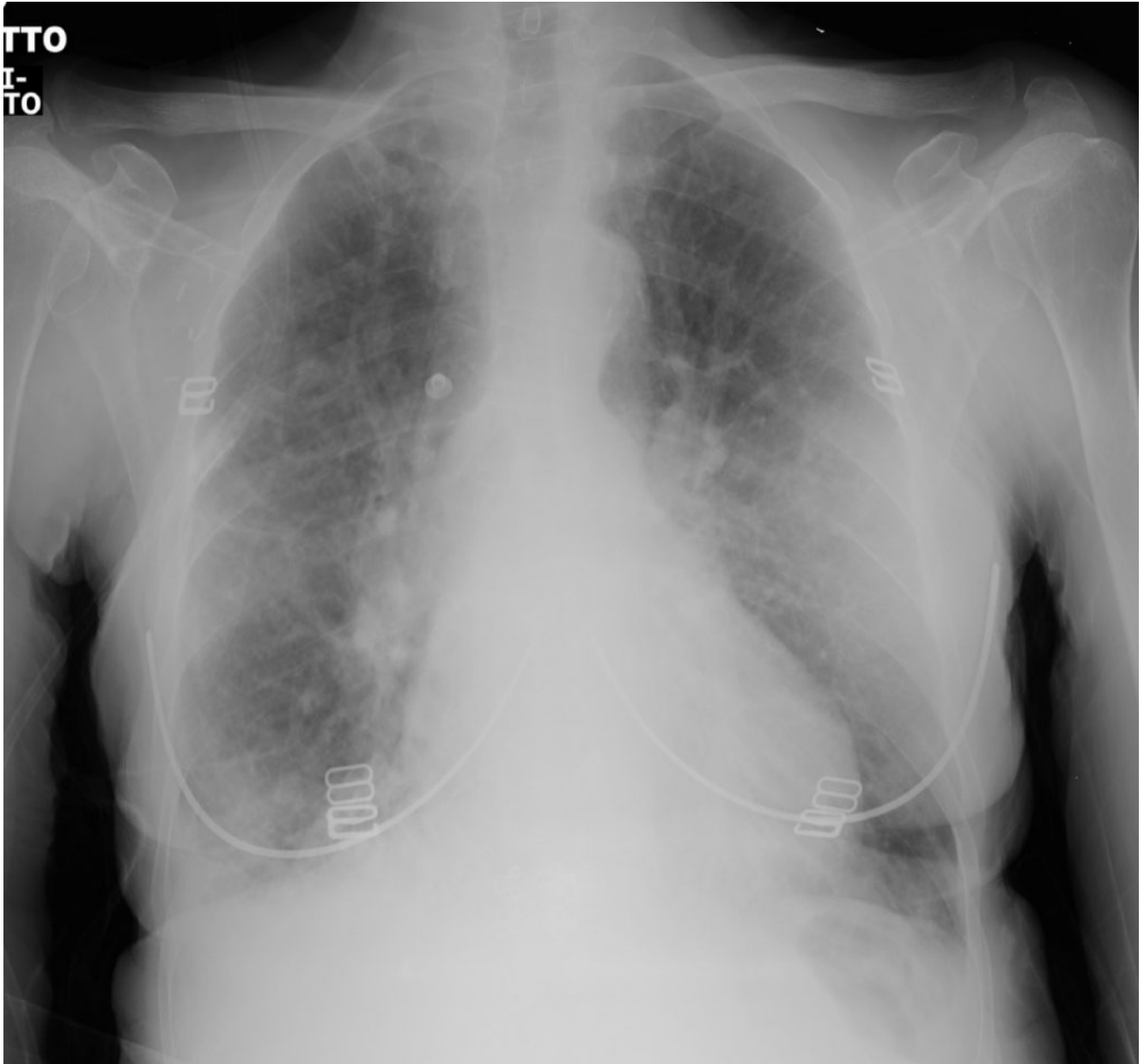

Diffuse interstitial markings and peripheral consolidations. Right pleural effusion.

The patient was hospitalized in a Covid-19 dedicated department with clinical improvement, as confirmed by CT scan performed 8 days after.





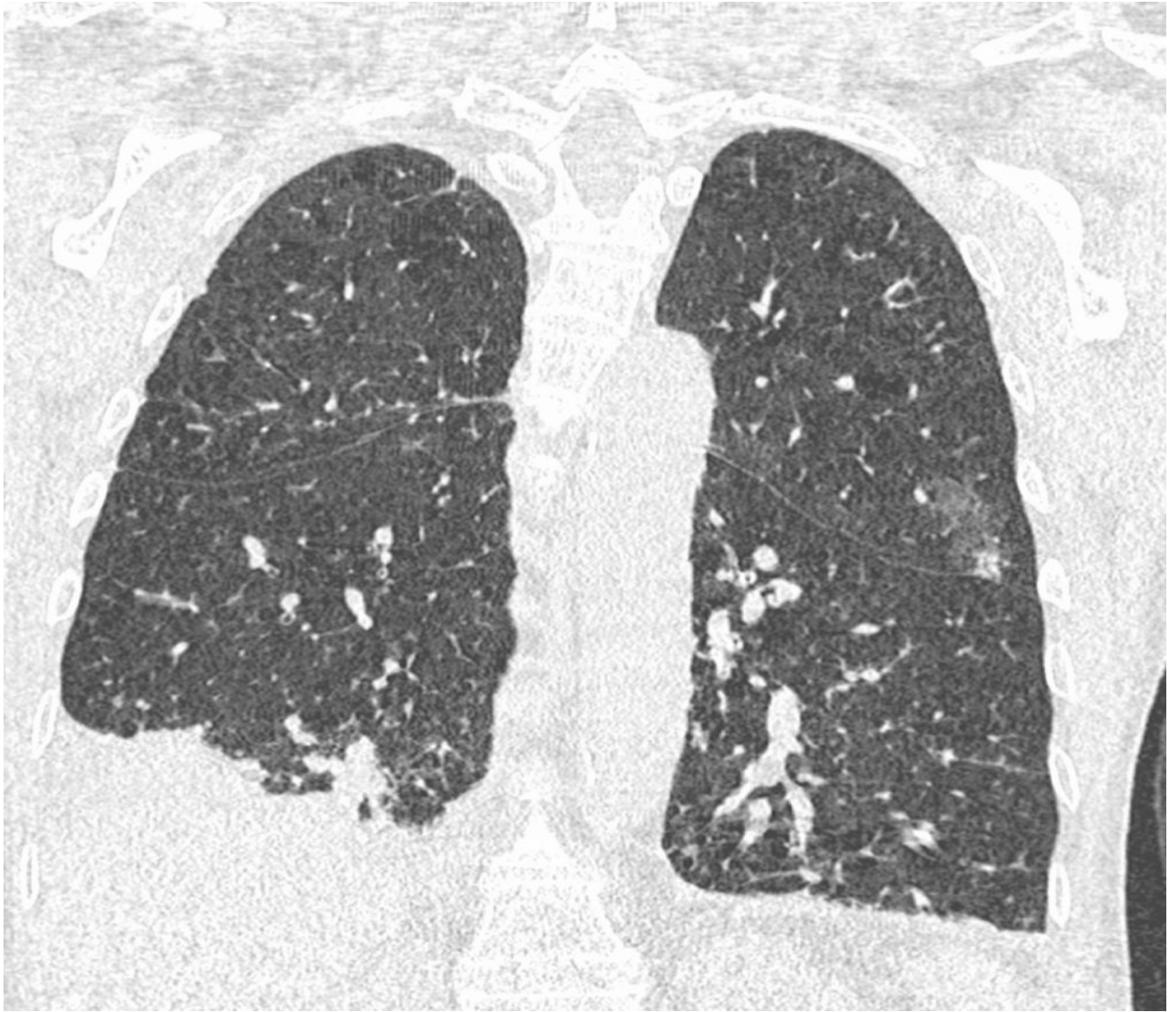

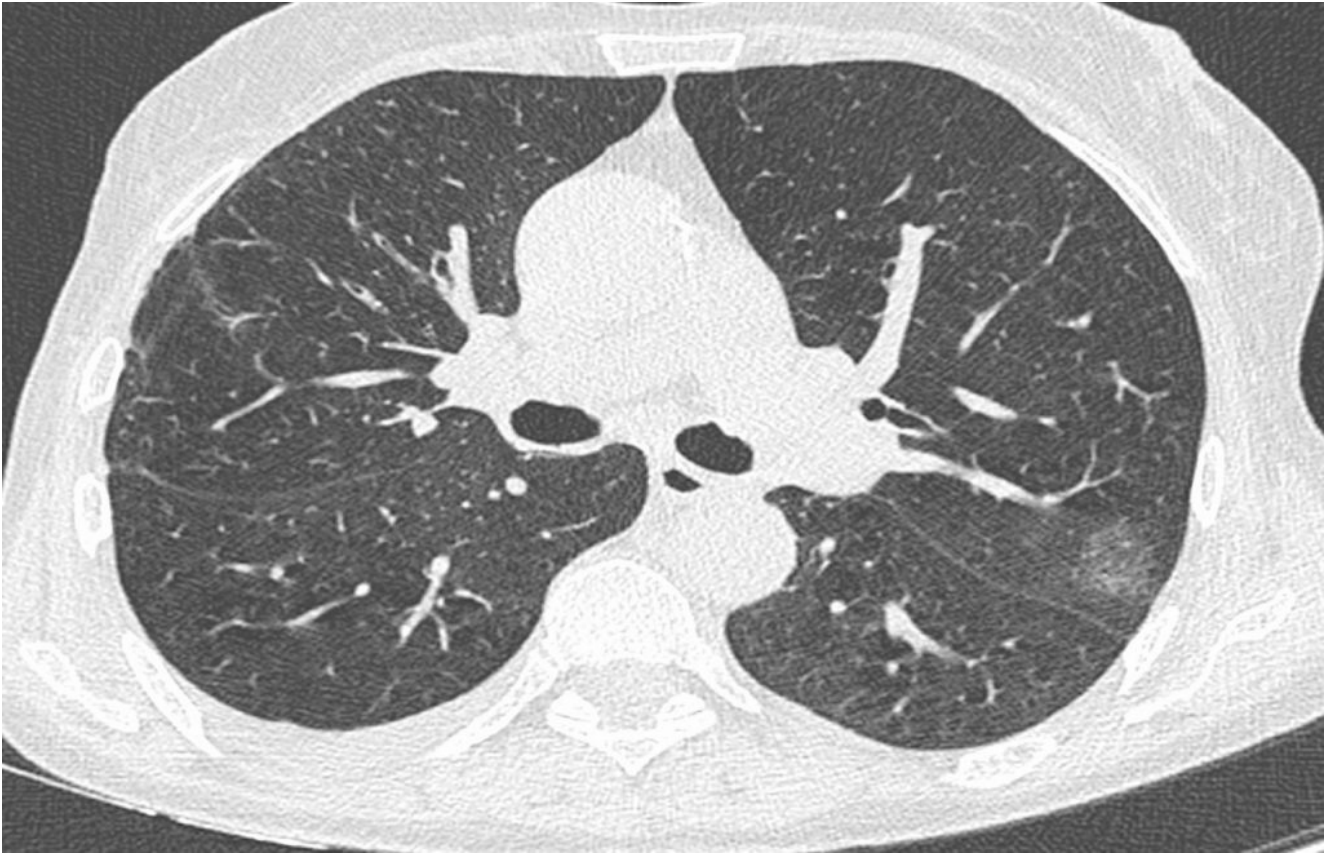

Small, blurred ground-glass opacities in the apicoposterior segment of the LUL and in the ML. bilateral pleural effusion, more evident on the right. Emphysema.